STS/EACTS Latin America Cardiovascular Surgery Conference November 15-17, 2018 Hilton Cartagena | Cartagena, Colombia The Society of Thoracic Surgeons EACTS

Aortic valvuloplasty: Ozaki Procedure





How do I perform the Ozaki procedure in children

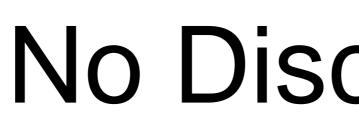



Pedro J. del Nido, MD **Boston Children's Hospital** Harvard Medical School

No Disclosures



Case: 16 y/o AS/AR

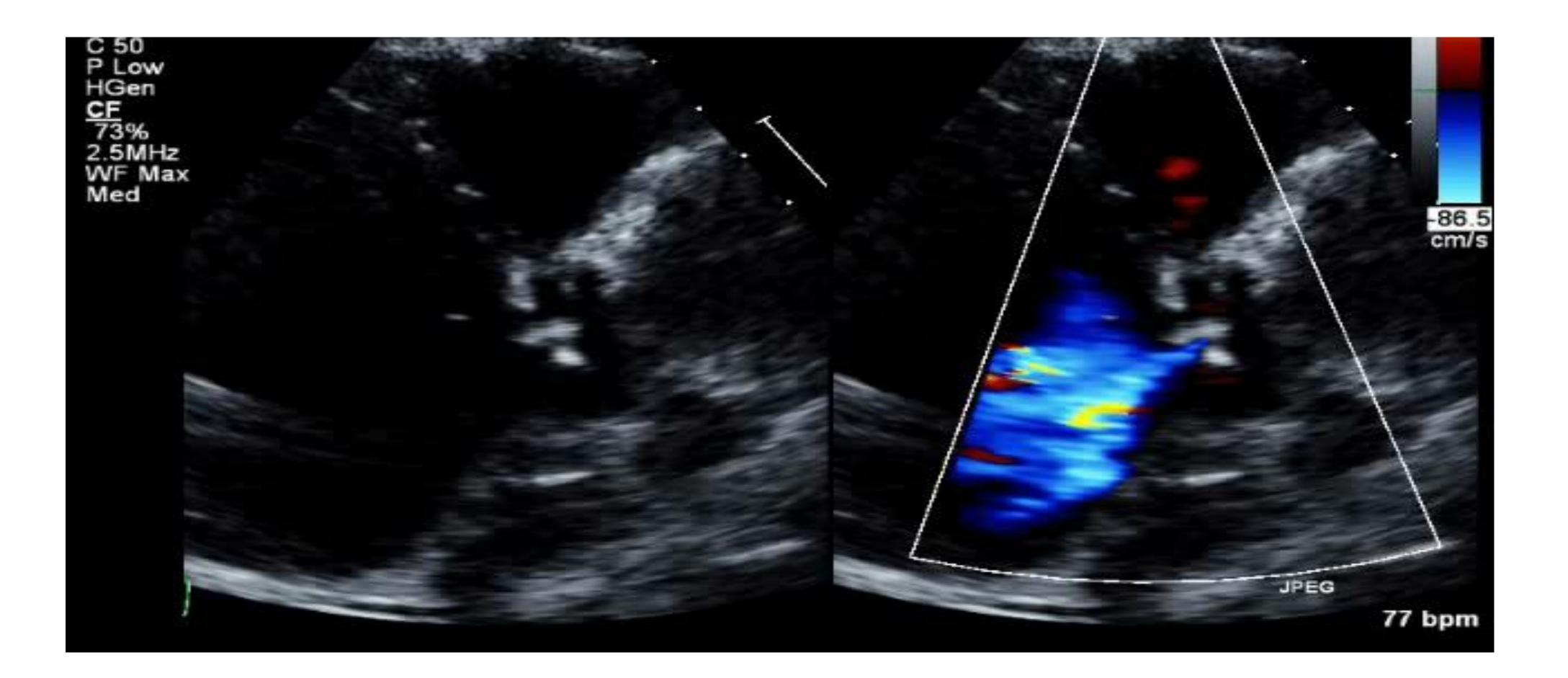

Results of Ao valve repair in teens (BCH)

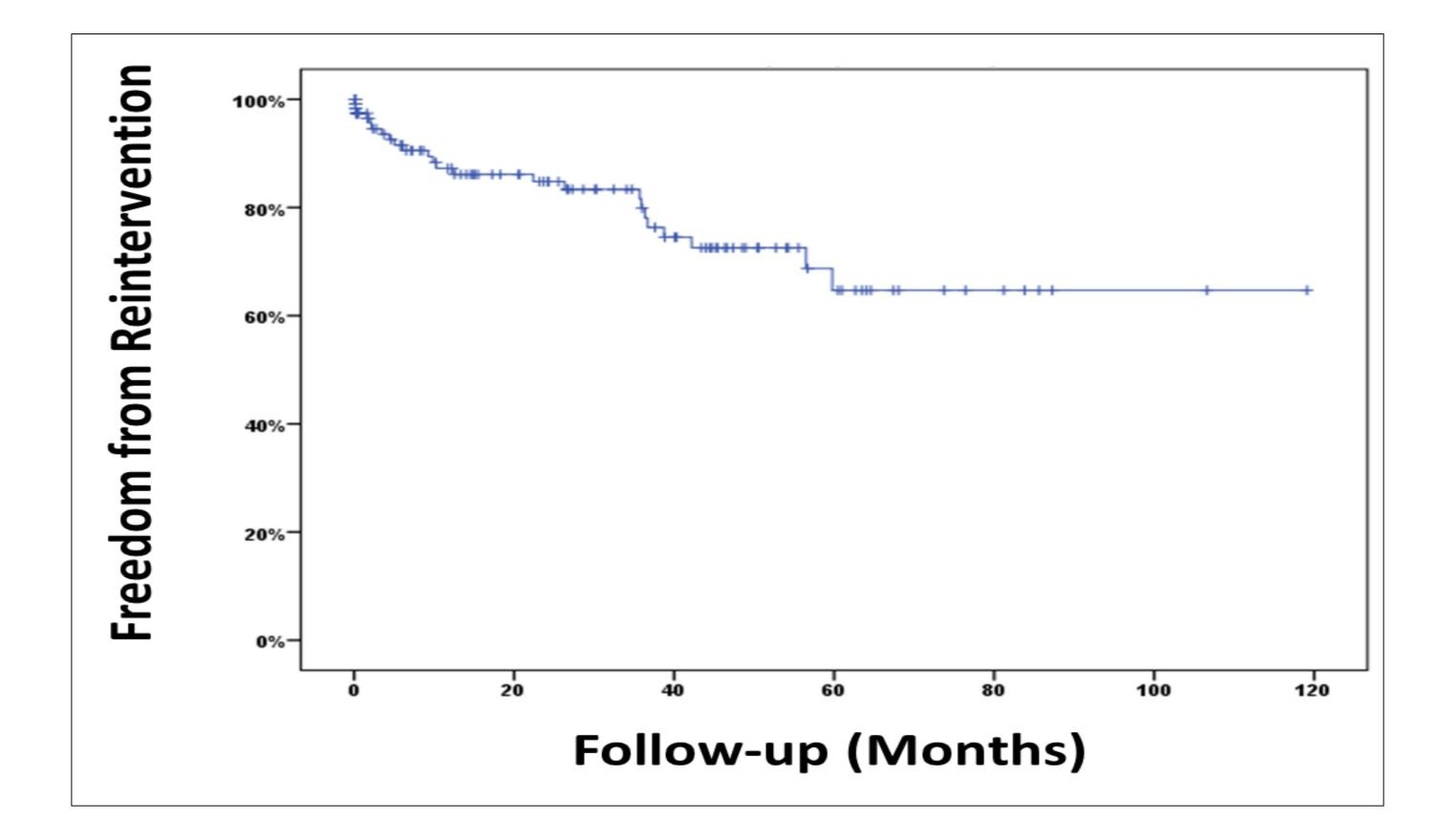

2005-2015 median age 15yrs. (11.5-22yrs.) n=121;

Aortic Valve Reconstruction: The Ozaki Technique

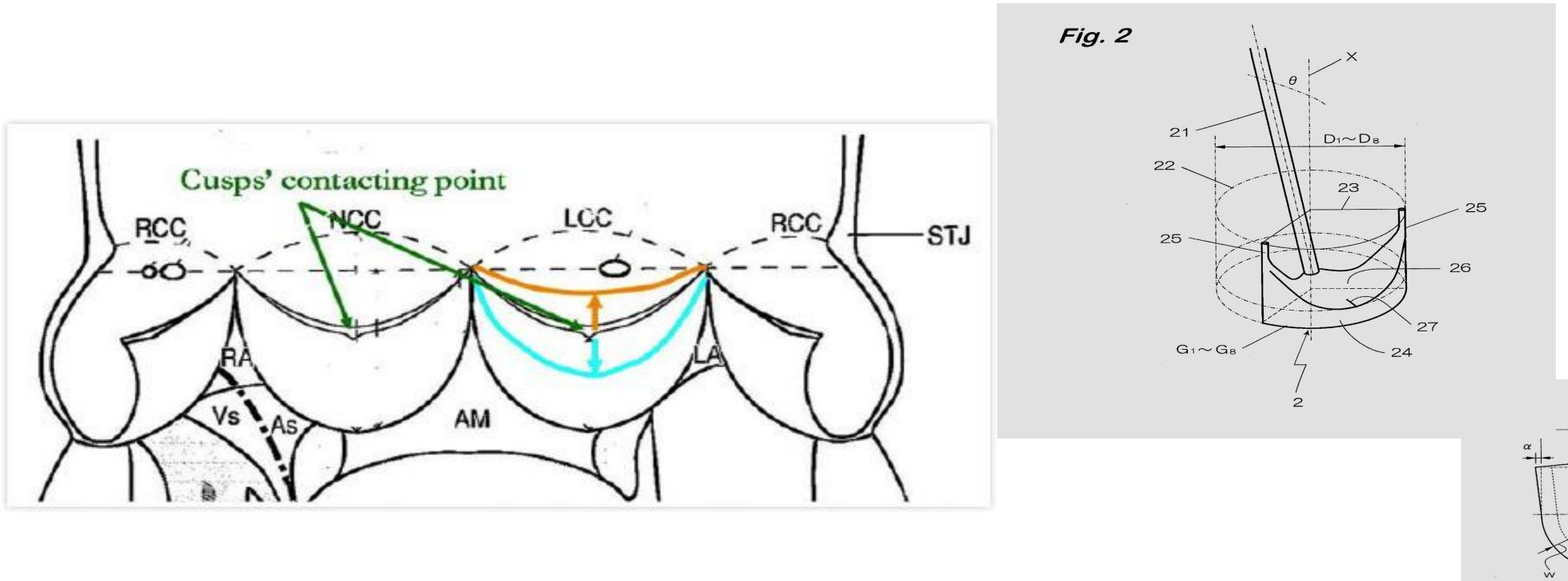

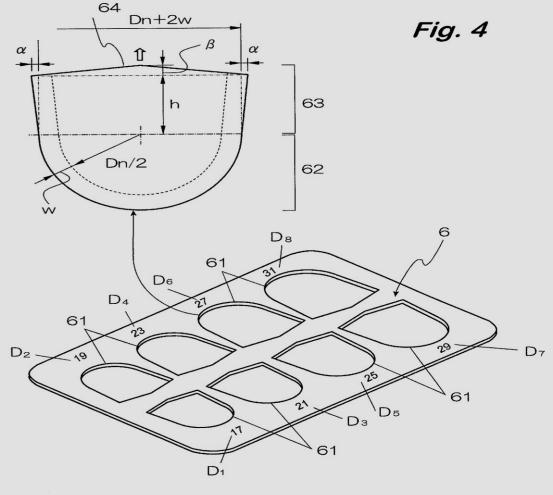

Boston Children's Experience

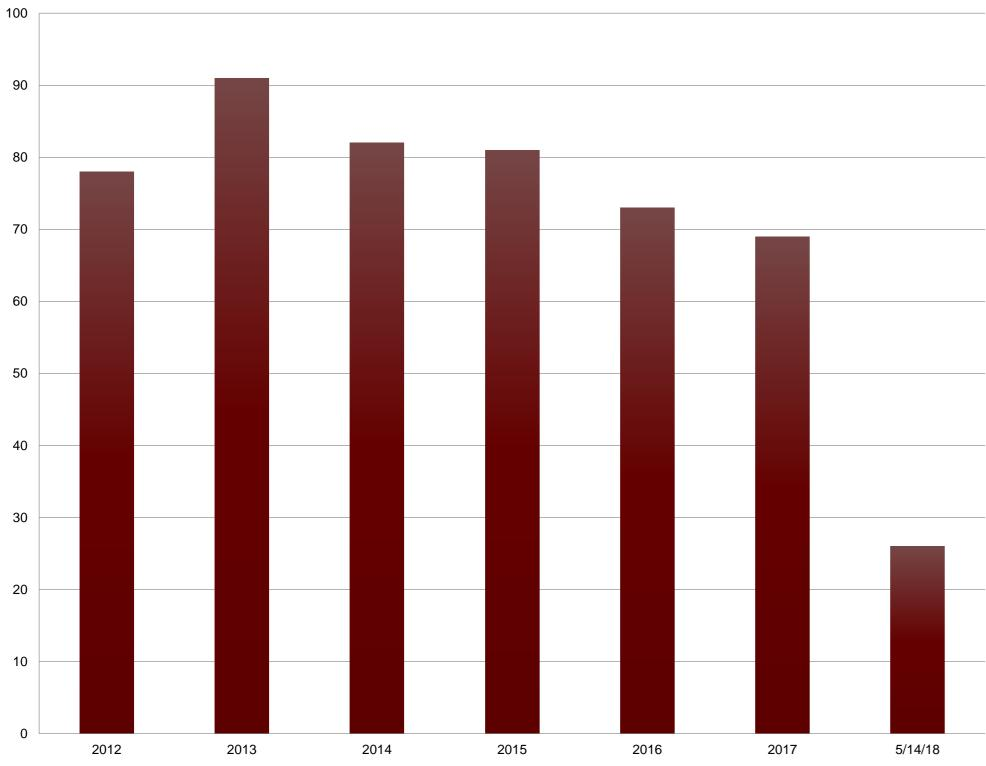

Total Aortic Valve procedures

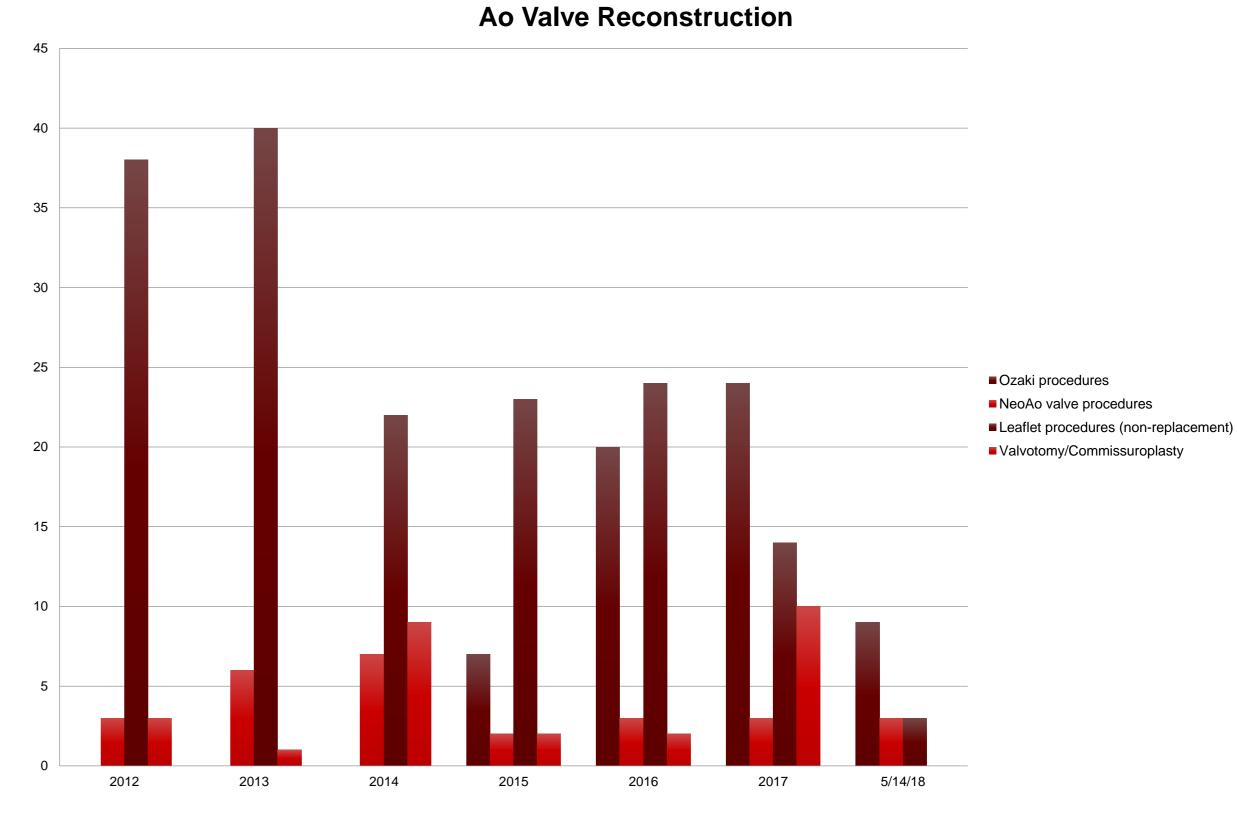



Inspection and Resection

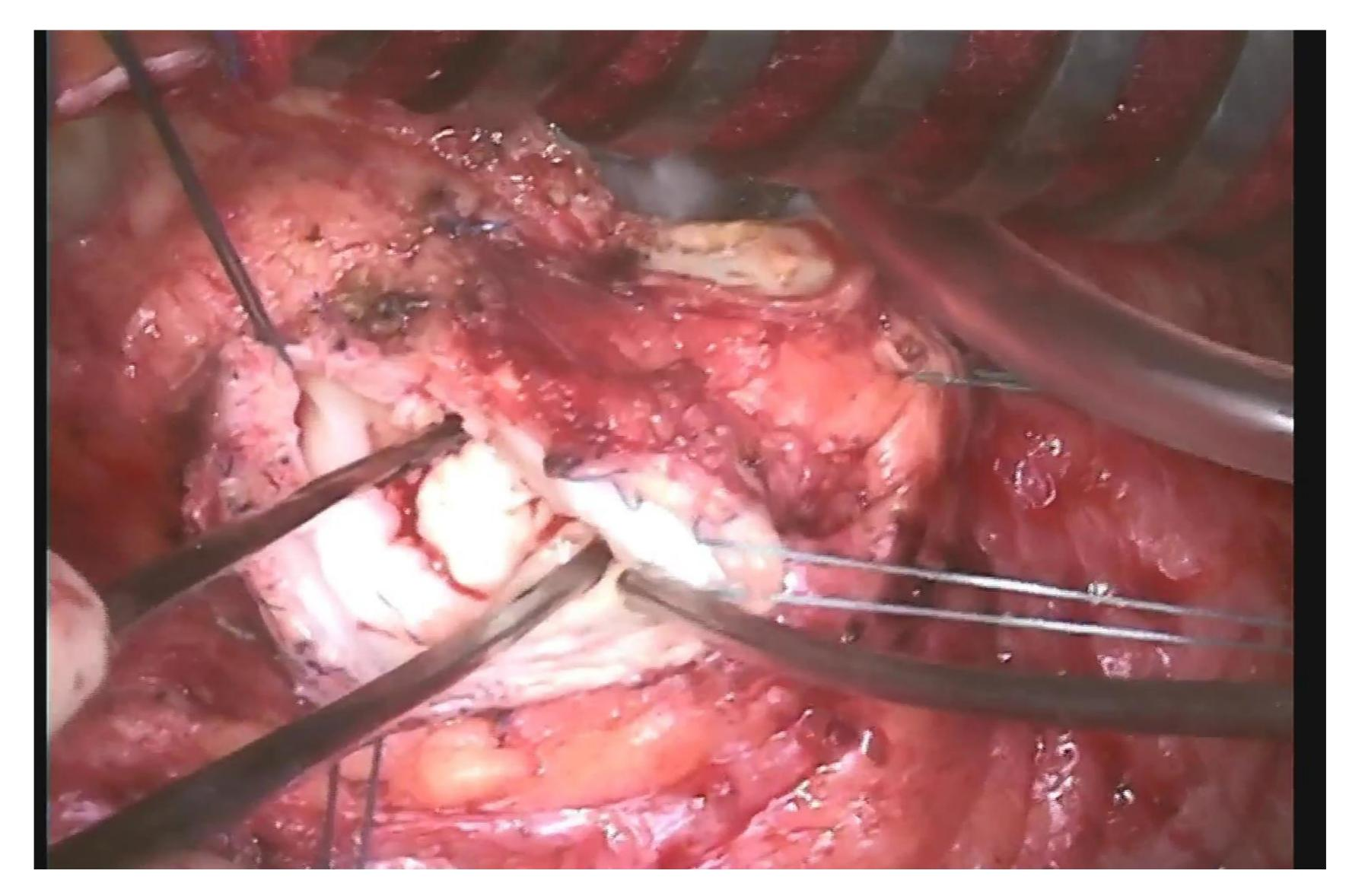

Marking Commissures

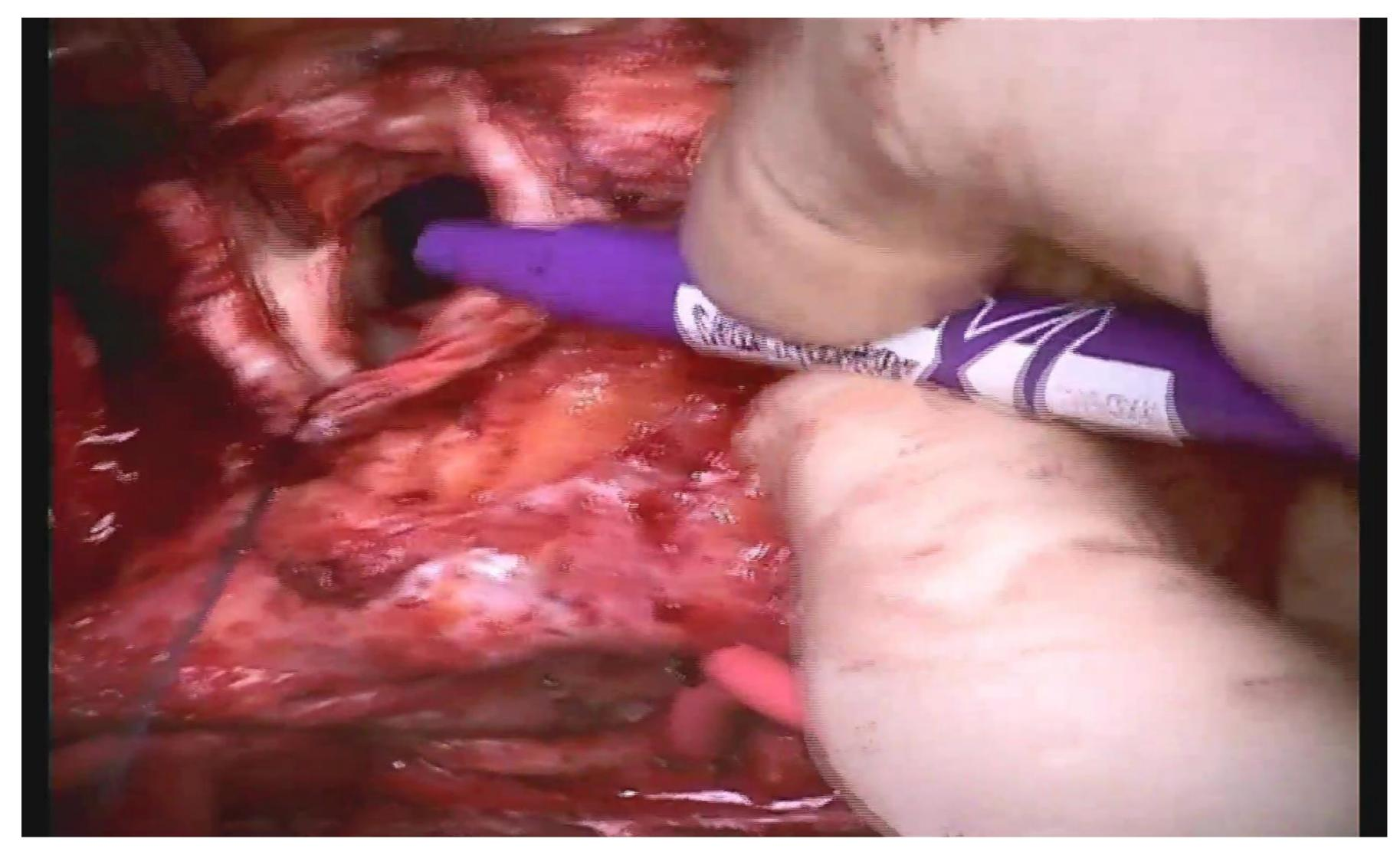

Sizing Valve Leaflets

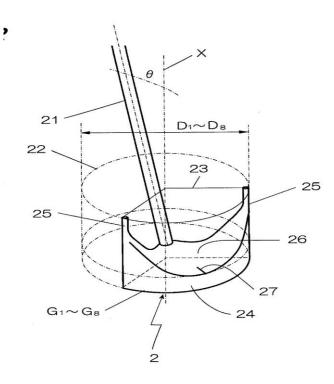

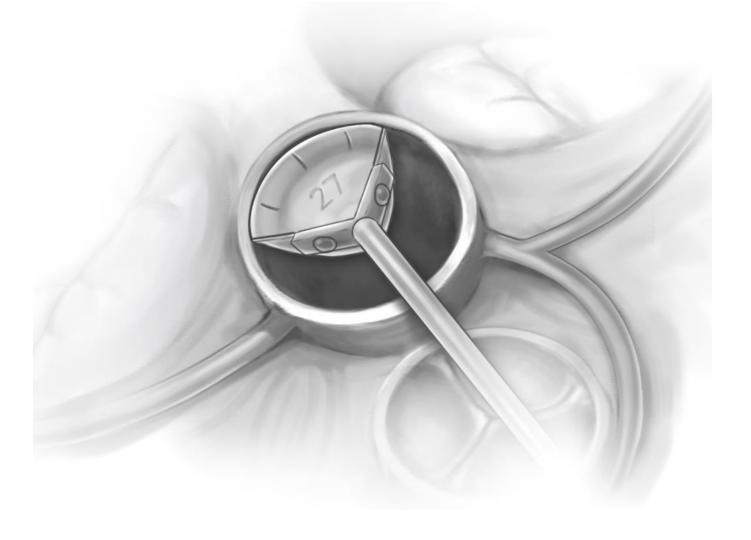

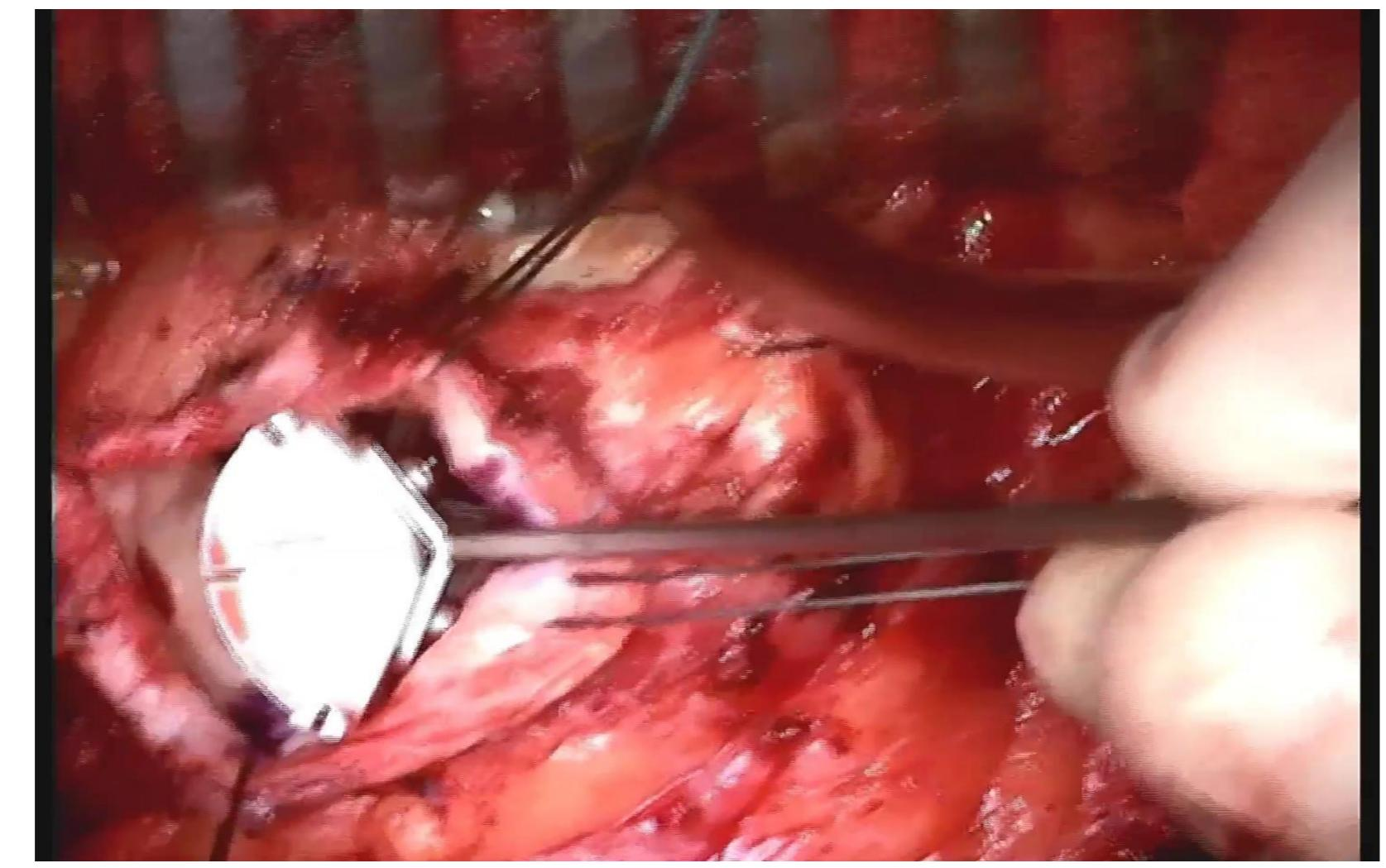



Marking Templates

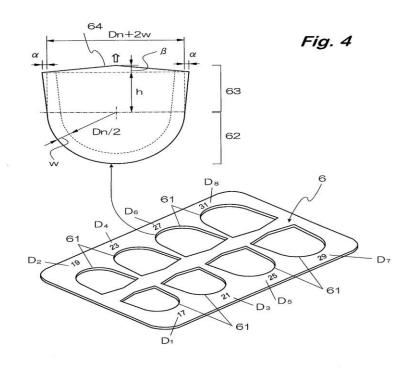

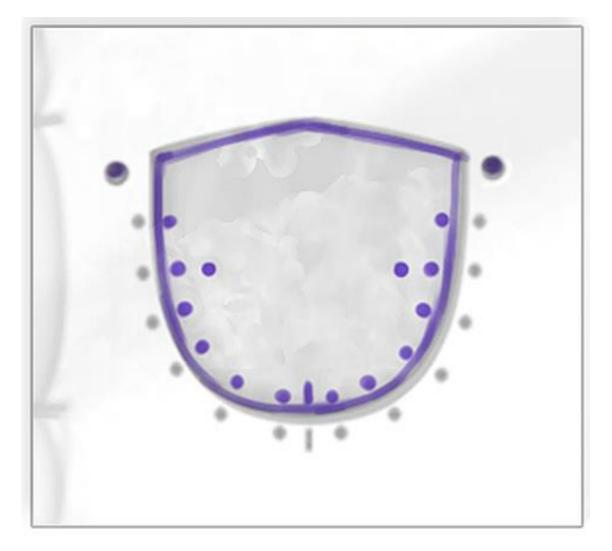

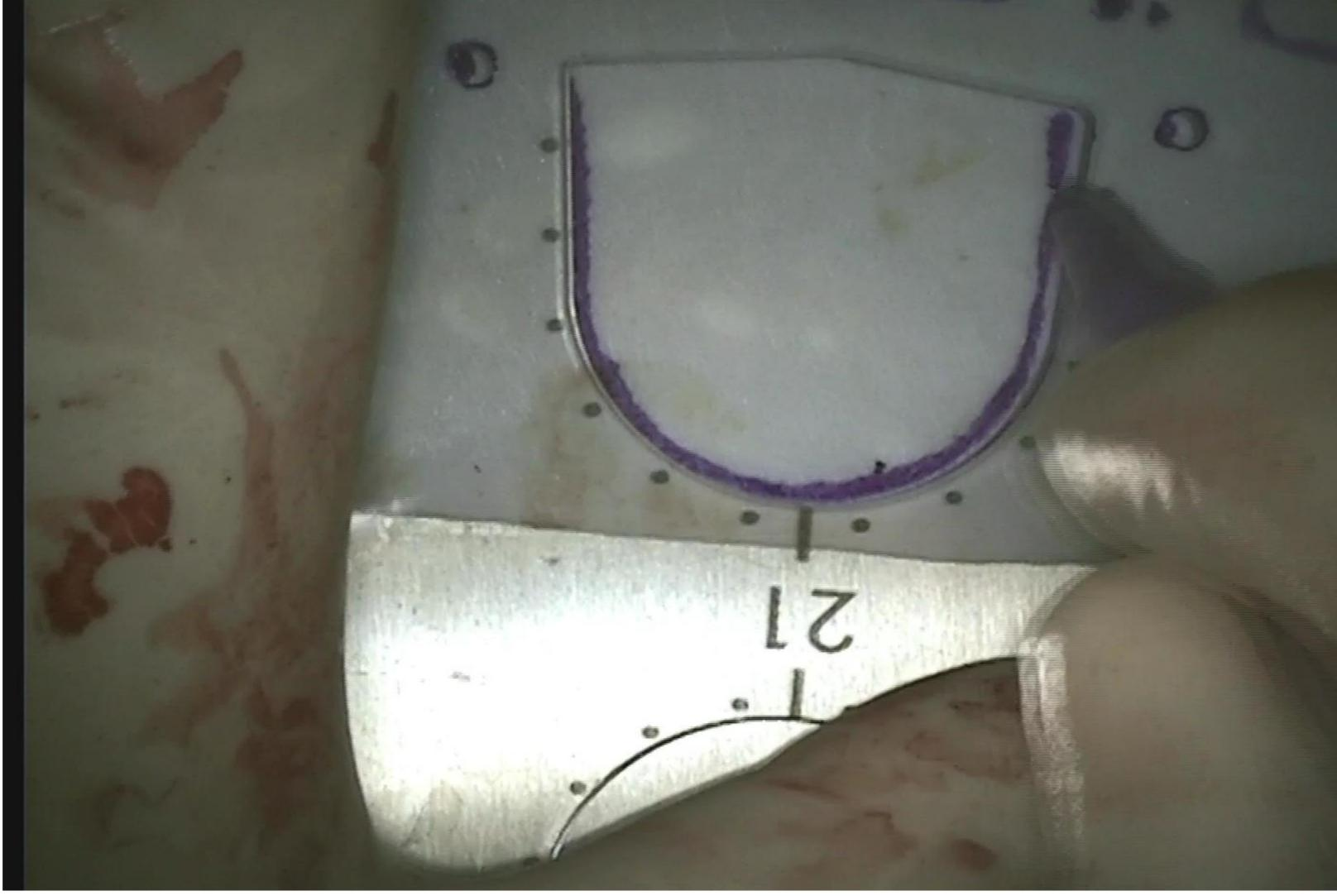



Tissue substitute material

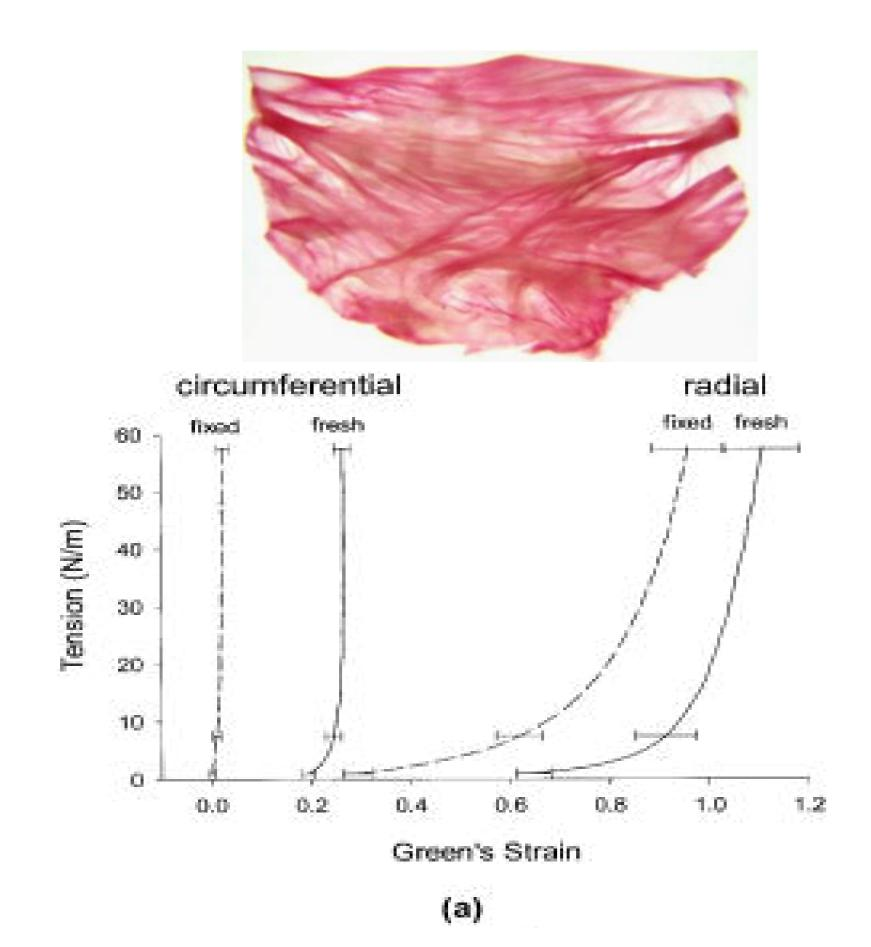

Billiar et al. J Biomech Eng. 2000 Feb;122(1):23-30

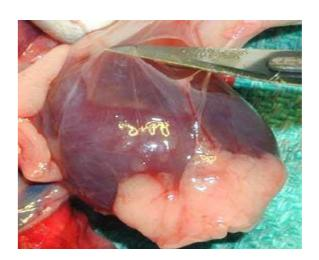

Pericardium

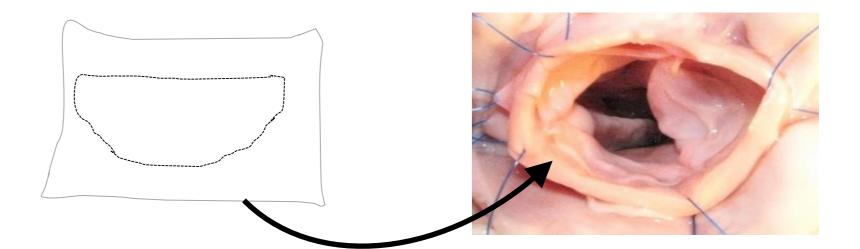

Suturing 1st leaflet

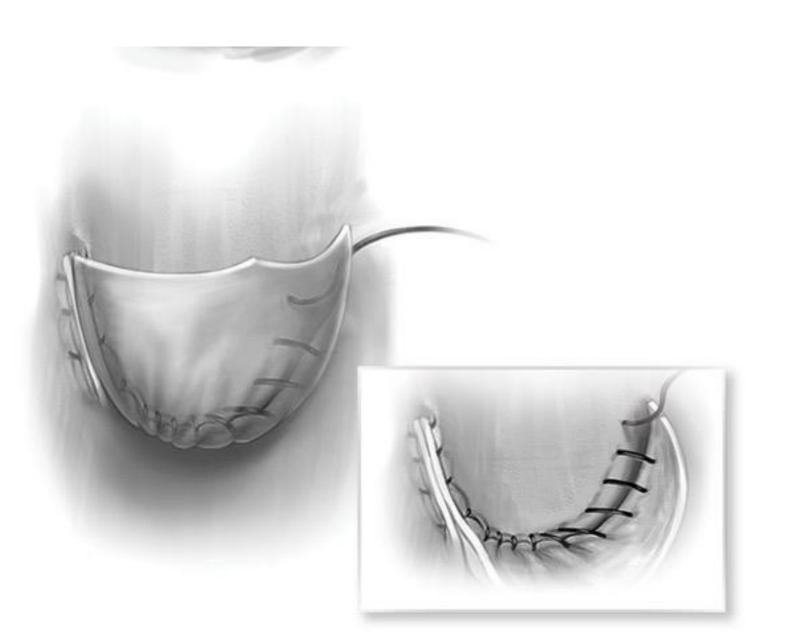

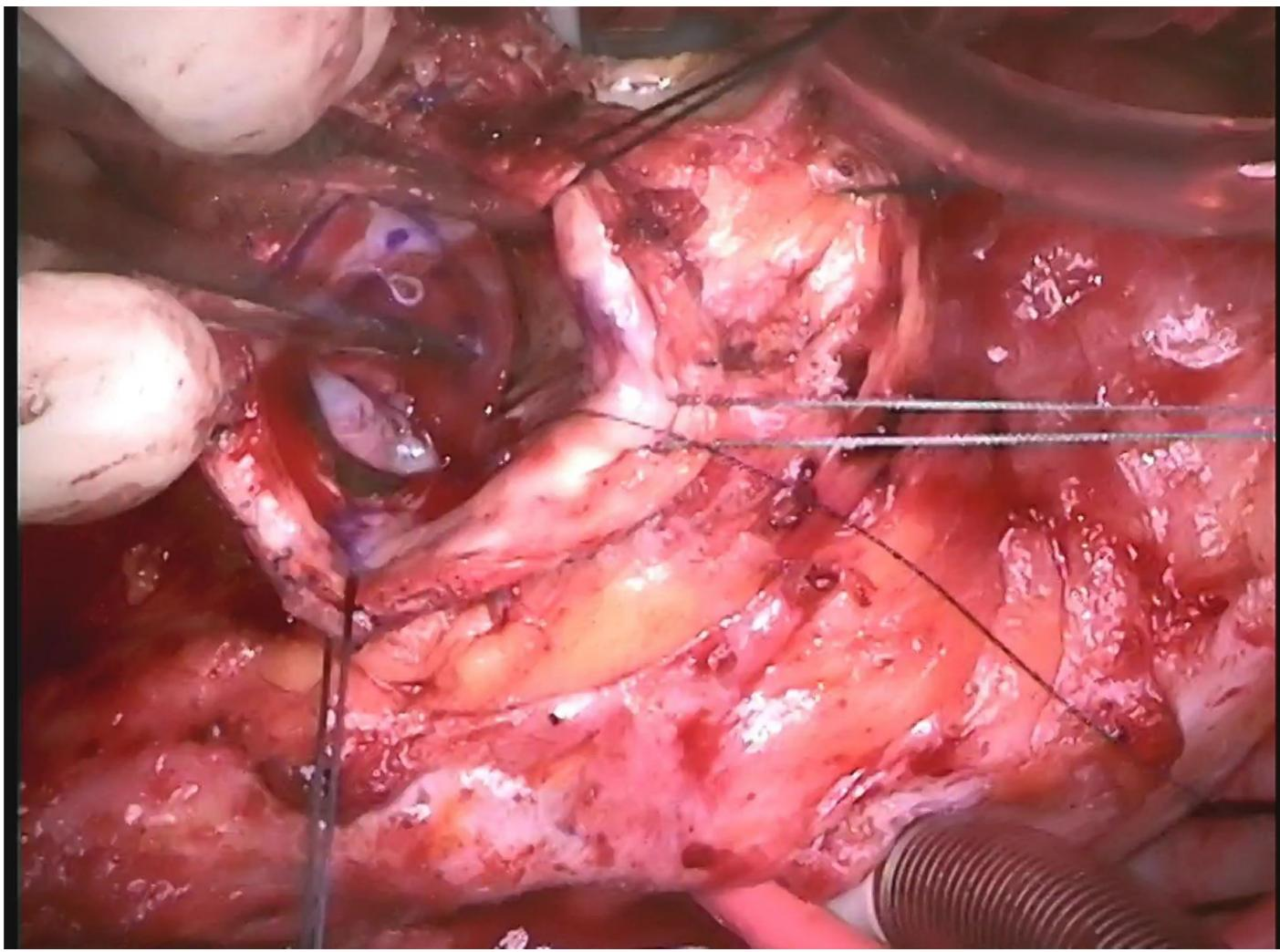



Second leaflet

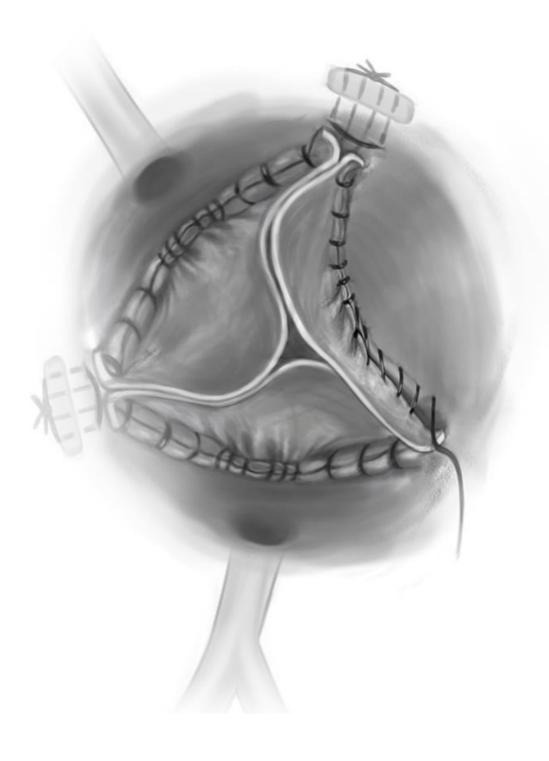

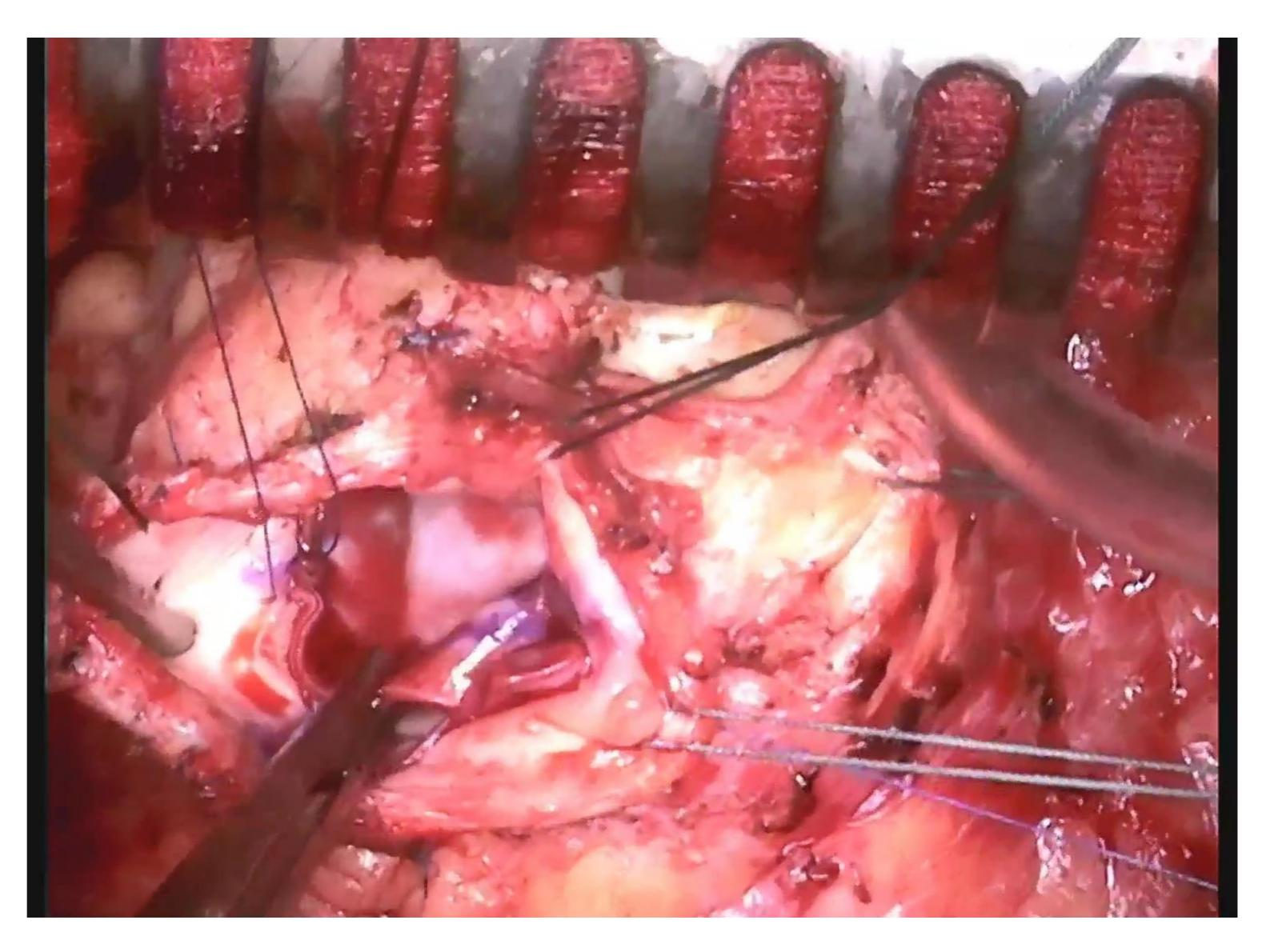

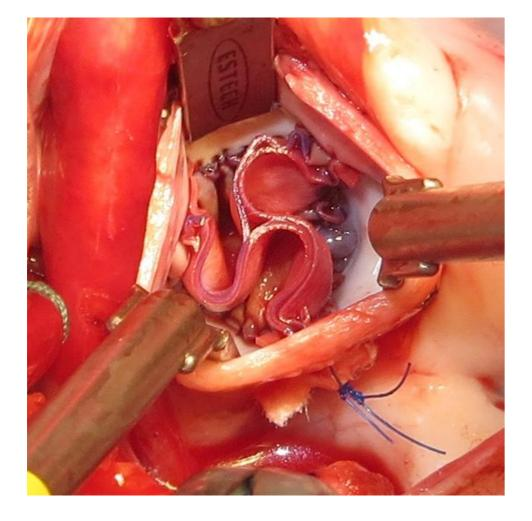

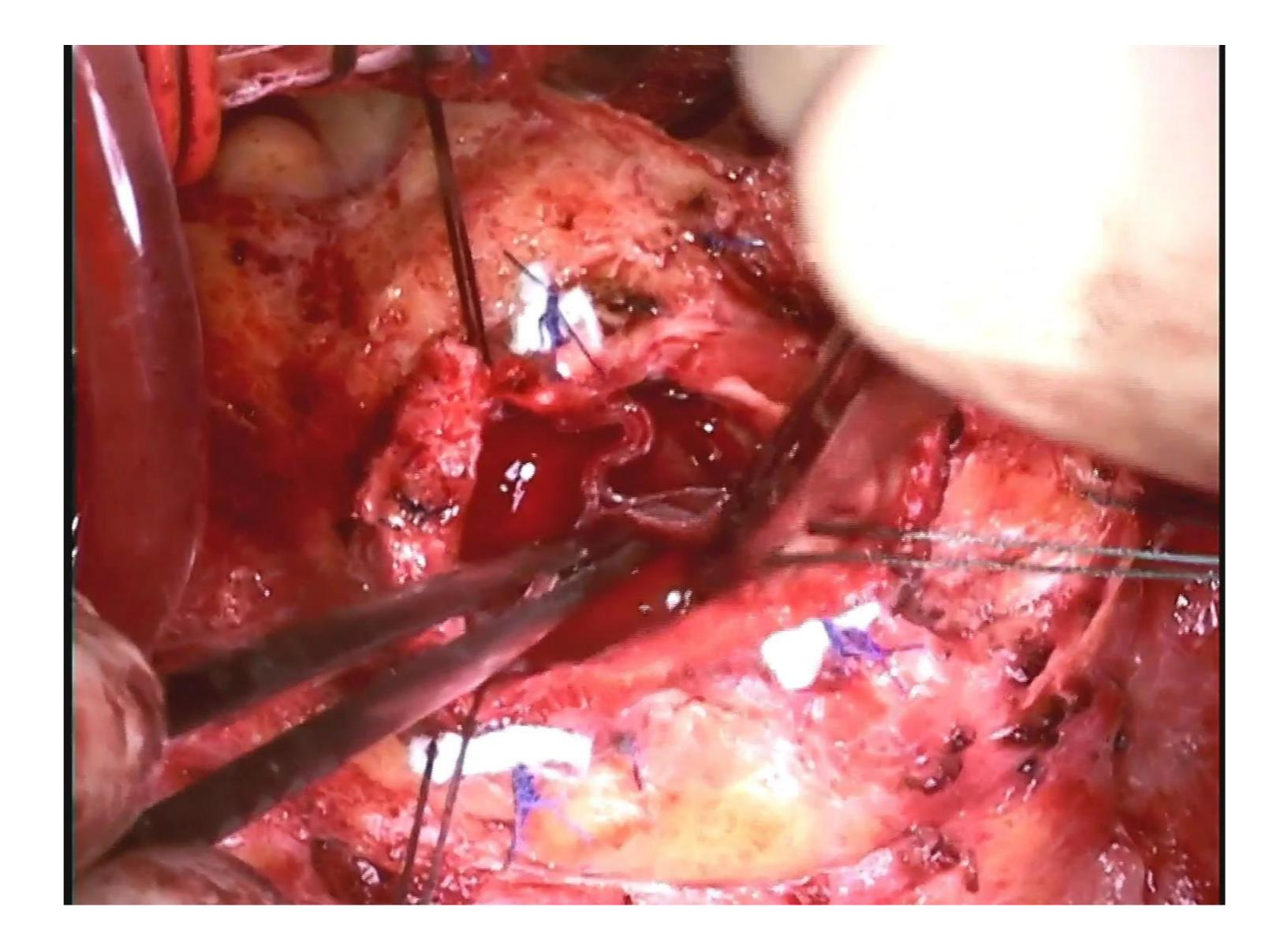

Single leaflet tear

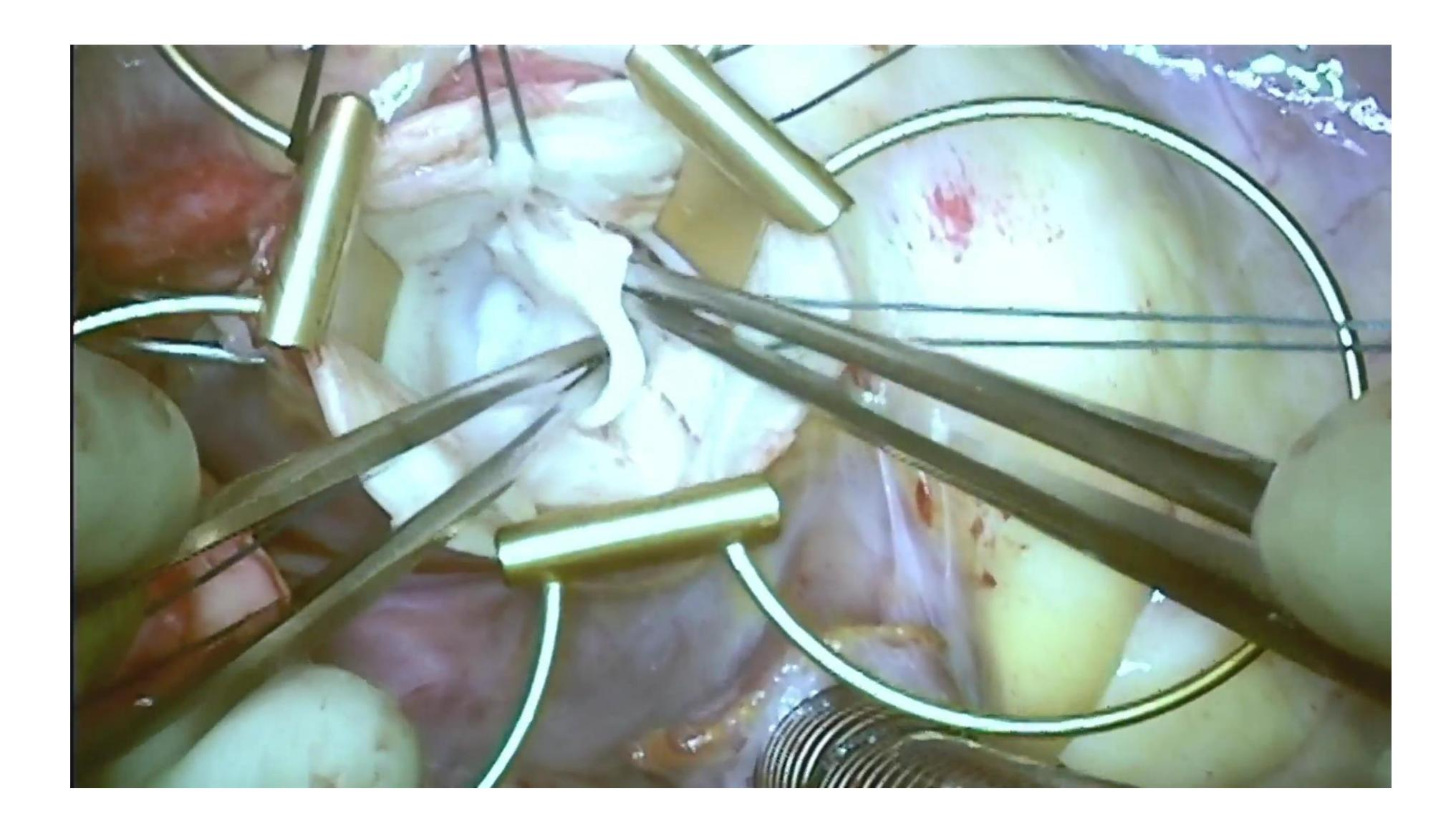

Suspending Non-coronary Leaflet

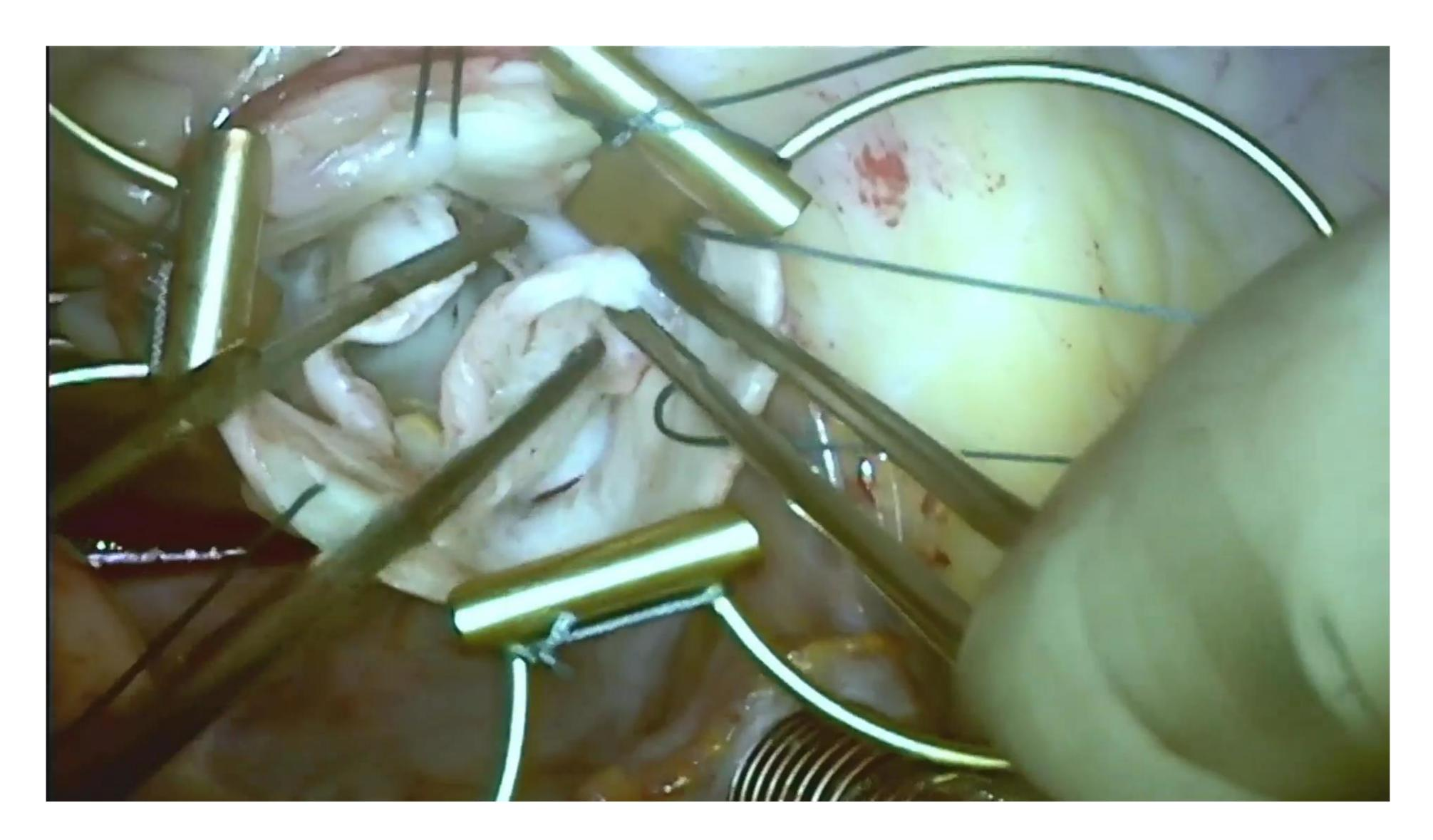

Sizing Anterior Leaflet

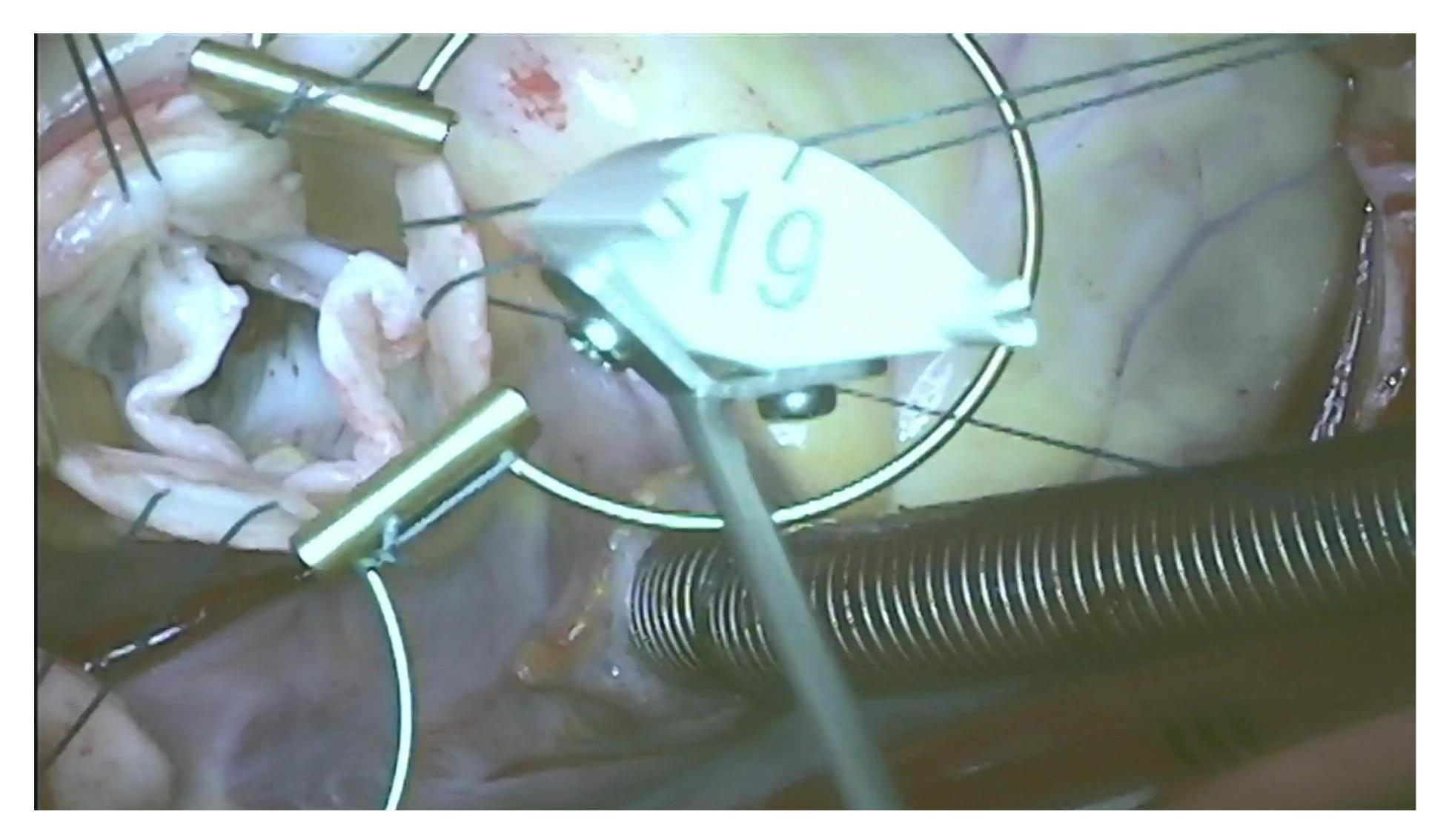

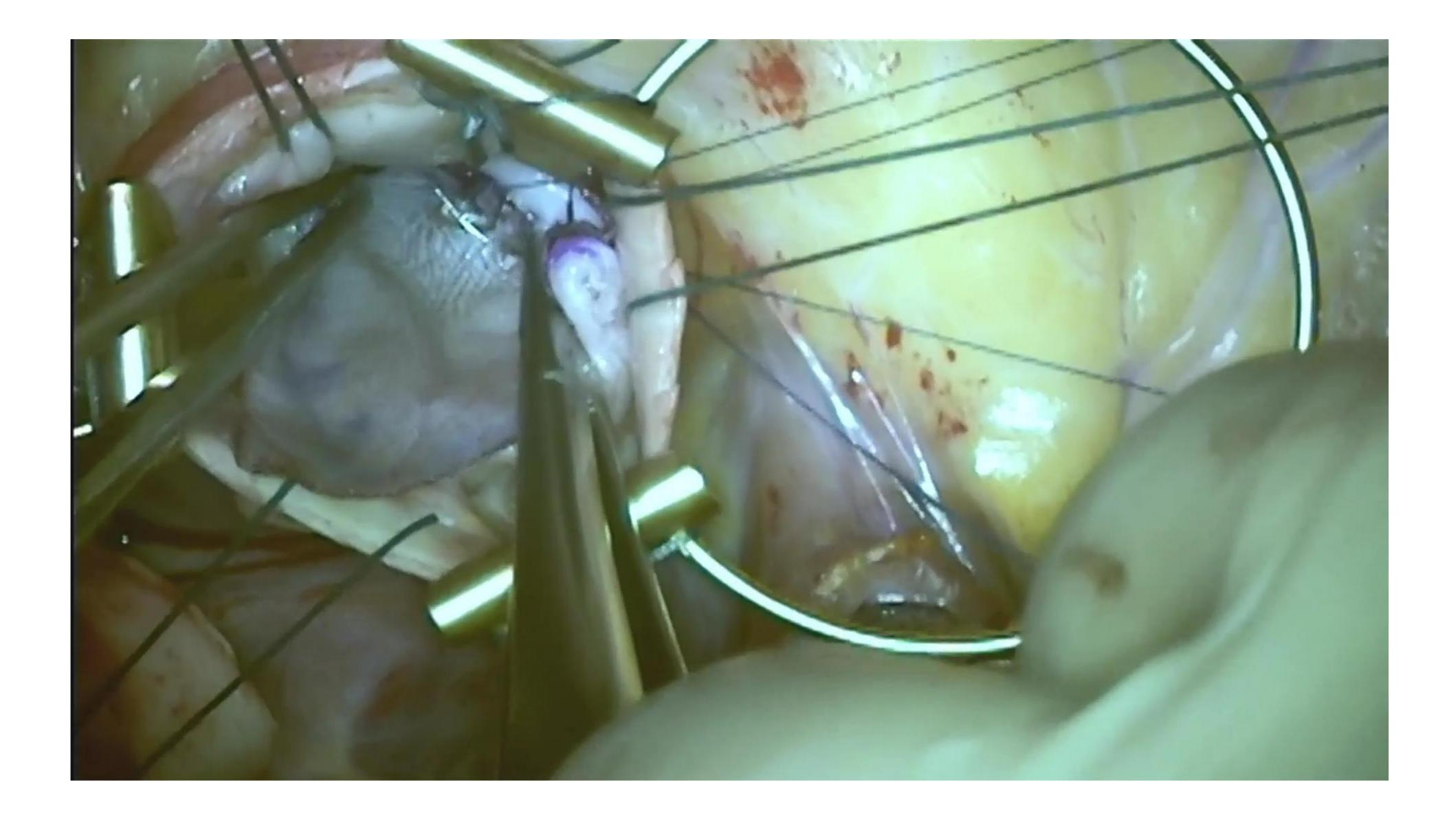

Final Inspection and Trimming



Post-operative Echo

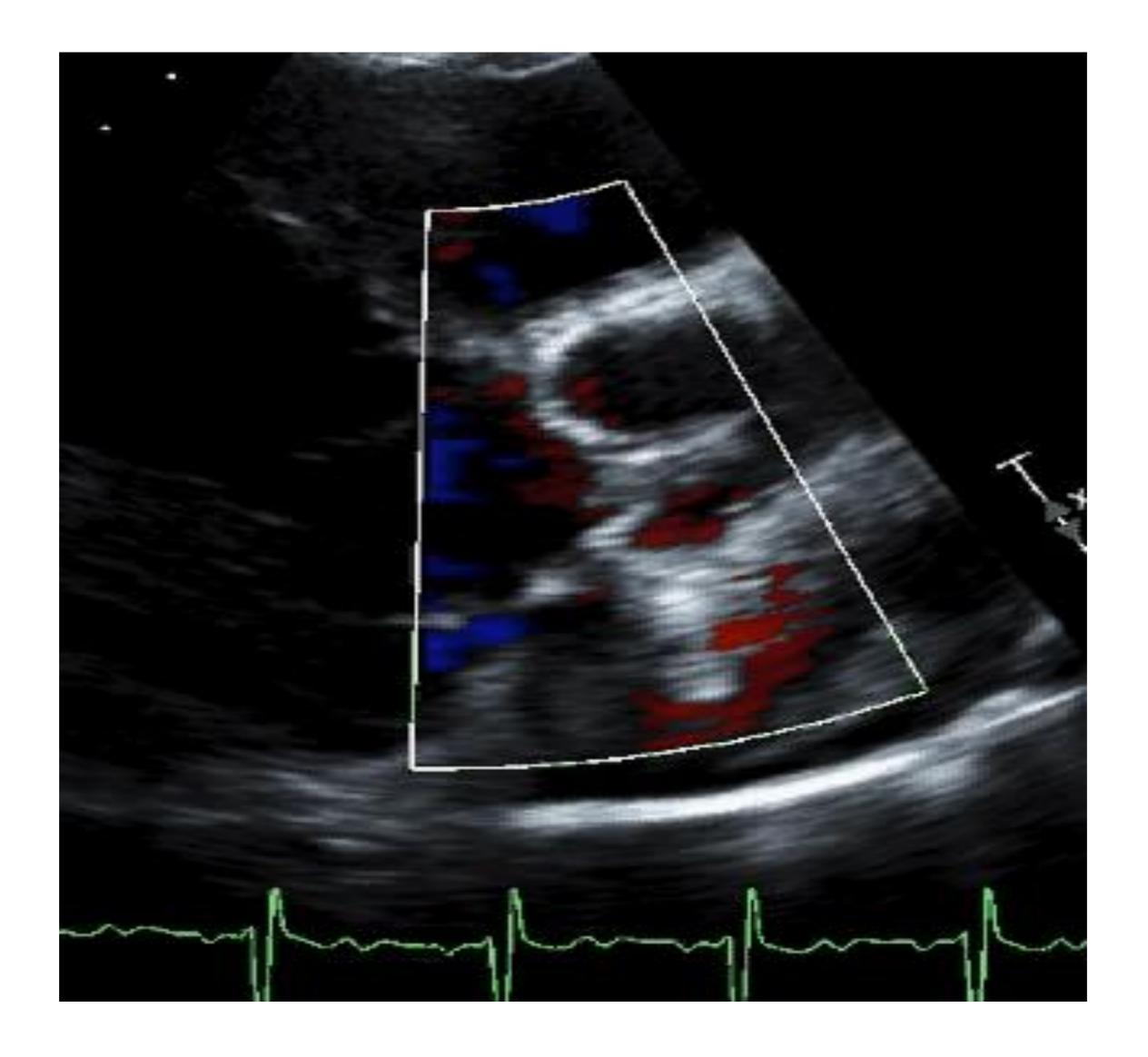

Root enlargement- Konno and Manougian procedures



